

Beneficiary Form

Name: JANVI

Age: 3 MONTHS

Sex: FEMALE

Brief details about the Beneficiary:

Janvi is a 3 Months old girl suffering from Congenital heart defect. She needs early surgery of BT SHUNT SURGERY. There are 7 family members and her father is the only earning family member. Janvi father is a labour and his monthly salary is approx 3000/-. The treatment is going to be in Max Super Speciality Hospital, Saket under the supervision of Dr. Neeraj Awasthy. The total estimate is Rs 3,50,000/- for the Surgery. Her family is not in a position to bear the expenses of her treatment.

About the Family:

Father's Name	Mr. Pankaj Kumar	Age	25	Edu	12 th	Occupation	Labour
Mother's Name	Mrs. Indu Kumari	Age	21	Edu	12 th	Occupation	Housewife
Family Member's	7	No. of Children's	1	No. of school going	0		
Earning Member's	1	Monthly Income	3000/- Rs	Belongs to	UP		

Medical Treatment

Hospital/Institution Name:	Max Super Speciality Hospital, Saket
Address:	1 2, Press Enclave Marg, Saket 110017
Diagnosis:	AVSO Interrupted IVC, usreticulum heart
Treatment Required:	BT STUNT SURGERY
Reg No:	SKDD866252
Total (approx.) Treatment/Surgery	3,50,000 (Three Lakh Fifty Thousand Rupees Only)

Reason for which sponsorship required: Surgery: Treatment:

Declaration:

I hereby declare that the information given above is true and I am not in position to afford expenditure expenses.


 Signature of Parents/ Guardian

Dr. Neeraj Awasthy
 MD, FNB (Pediatric Cardiology)
 Principal Consultant & In-charge - Pediatric Cardiology
 Max Super Speciality Hospital (East Block)
 (A unit of Devki Devi Foundation)
 2, Press Enclave Road, Saket, New Delhi - 110 017
 Regn. No.- MHT-20171, GMC-6125

 Authorized Signatory

Diya Medicare Foundation is Registered Trust

Donation to Diya Medicare Foundation are eligible for deduction under Section 80 G of the Income Tax Act, 1961.



To

Diya Medicare Foundation

New Delhi

Dear Sir / Madam

This letter is regarding, Janvi, 3 hemiazygos months old, Girl (R/O UP.), Daughter of Mr Pankaj Kumar is a case of Congenital Heart Defect, complete AV Canal Defect, Large Muscular VSD amounting to single ventricle and interrupted IVC with continuation to LSVC. Patient needs early surgery of BD Shunt Surgery. The estimate cost this surgery is Rs – 3,50,000/- (three lakh fifty thousand only).

The family requires finance assistance of above said amount (Rs-3,50,000\-) for same so kindly help them in all possible way

Authorized Signatory


Dr. Neeraj Awasthy
MD, FNB (Pediatric Cardiology)
Principal Consultant & In-charge - Pediatric Cardiology
Max Super Speciality Hospital (East Block)
(A unit of Devki Devi Foundation)
2, Press Enclave Road, Saket, New Delhi - 110 017
Regn. No.- MCI-20171, GMC-0125

Dr. Neeraj Awasthy


Max Super Speciality Hospital, Saket
(East Block) - A Unit of Devki Devi Foundation
(Devki Devi Foundation registered under the Societies Registration Act XXI of 1860)
Regd. Office 2, Press Enclave Road, Saket, New Delhi-110 017
For medical service queries or appointments call +91 11 2651 5050
Fax +91 11-2651 0050
www.maxhealthcare.in



Dated: 28/6/2021

To Whomsoever It May Concern

This is to certify that Baby Janvi Yadav, 3 months female is a known case of congenital heart defect, complete AV Canal defect, large ostium primum ASD with small secundum ASD shunting left to right, Large muscular VSD amounting to single ventricle and interrupted IVC with hemiazygos continuation to LSVC. Patient will need BT Shunt surgery. The approximate cost of the procedure would be Rs.3.50 Lac.


Dr. Neeraj Awasthy
MD, FNB
Principal, Consultant & Incharge.
Pediatric Cardiology
Max Heart and Vascular Institute
New Delhi, India

Dr. Neeraj Awasthy
MD, FNB (Pediatric Cardiology)
Principal, Consultant & Incharge, Pediatric Cardiology
Max Super Speciality Hospital (East Block)
Unit 2, Press Enclave Road, Saket, New Delhi - 110 017
Regn. No. - MCI-20171, Date: 6/25

Paediatric Echocardiography

DR NEERAJ AWASTHY

MD, FNB (Pediatric Cardiology)

Principal Consultant & Incharge - Pediatric Cardiology

Name : JANVI YADAV	Date : 25.06.2021
Age : 3 MONTHS/F	Max ID : SK00-826252
SPO2 : 70%	Mobile : +91-11-2651 5050, +91-7832480870
Weight (Kg): 4	HR (beat/min): 130
Email : neeraj.awasthy@maxhealthcare.com	
: n awasthy@yahoo.com	

SITUS INVERSUS, LEVOCARDIA, AV CONCORDANCE, VA DISCORDANCE

D-LOOPED VENTRICLES, MALPOSED GREAT VESSELS

INTERRUPTED IVC WITH HEMIAZYGOS CONTINUATION TO LSVC ; BILATERAL SVC WITH LSVC DRAINING TO CORONARY SINUS

COMPLETE AV CANAL DEFECT WITH UNBALANCED DVENTRICLES WITH HYPOPLASTIC LV

LARGE OSTIUM PRIMUM ASD WITH SMALL SECUNDUM ASD SHUNTING LEFT TO RIGHT

LARGE MUSCULAR VSD AMOUNTING TO SINGLE VENTRICLE

MILD RIGHT AVVR

TRIVIAL LEFT AVVR

DORV WITH AORTA ANTERIOR TO PA

NO SUBAORTIC ONSTRUCTION, NO AR

SEVERE INFUNDIBULAR AND VALVAR PS; PG : 68MMHG

HYPOPLASTIC AND CONFLUENT BRANCH PAS

RPA : 3.9MM, LPA : 3.9MM

NORMAL SEPTAL MOTION

ADEQUATE VENTRICULAR FUNCTION

LEFT ARCH, NO COA/PDA/APW

NORMAL CORONARIES

NO IVC CONGESTION

NO PERICARDIAL EFFUSION

(Mr Swait's)

ECs

CT Pelvic Brio

fellowly honest

BT 2nd may

Adv...

- Congenital, controlled

- Tob. 2ND FERAL 5mg TDS
(10mg)

- Review on Monday (28/6/21)

Dr. Neeraj Awasthy

Head Principal Consultant And Incharge

Department Of Paediatric Cardiology

Dr. Gaurav Kumar

Consultant

Paediatric Cardiology

Dr. Aditya Bhat

Associate Consultant

Paediatric Cardiology

Dr. Narmad Narayan
RIMS, Cardiology (Hon)

Max Super Speciality Hospital, Saket

(East Block) - A Unit of Devki Devi Foundation

(Devki Devi Foundation registered under the Societies Registration Act XXI of 1860)

Regd. Office: 2, Press Enclave Road, Saket, New Delhi-110 017

For medical service queries or appointments, call: +91-11 2651 5050

Fax: +91-11-2651 0050


MC-2018
Issued on: 15.06.2018
Valid till: 15.06.2021

Study Date: 12/06/2021 01:58 PM
Performed By: DR DINANATH KUMAR DM
Referring Physician: DR SUNIL KUMAR MD



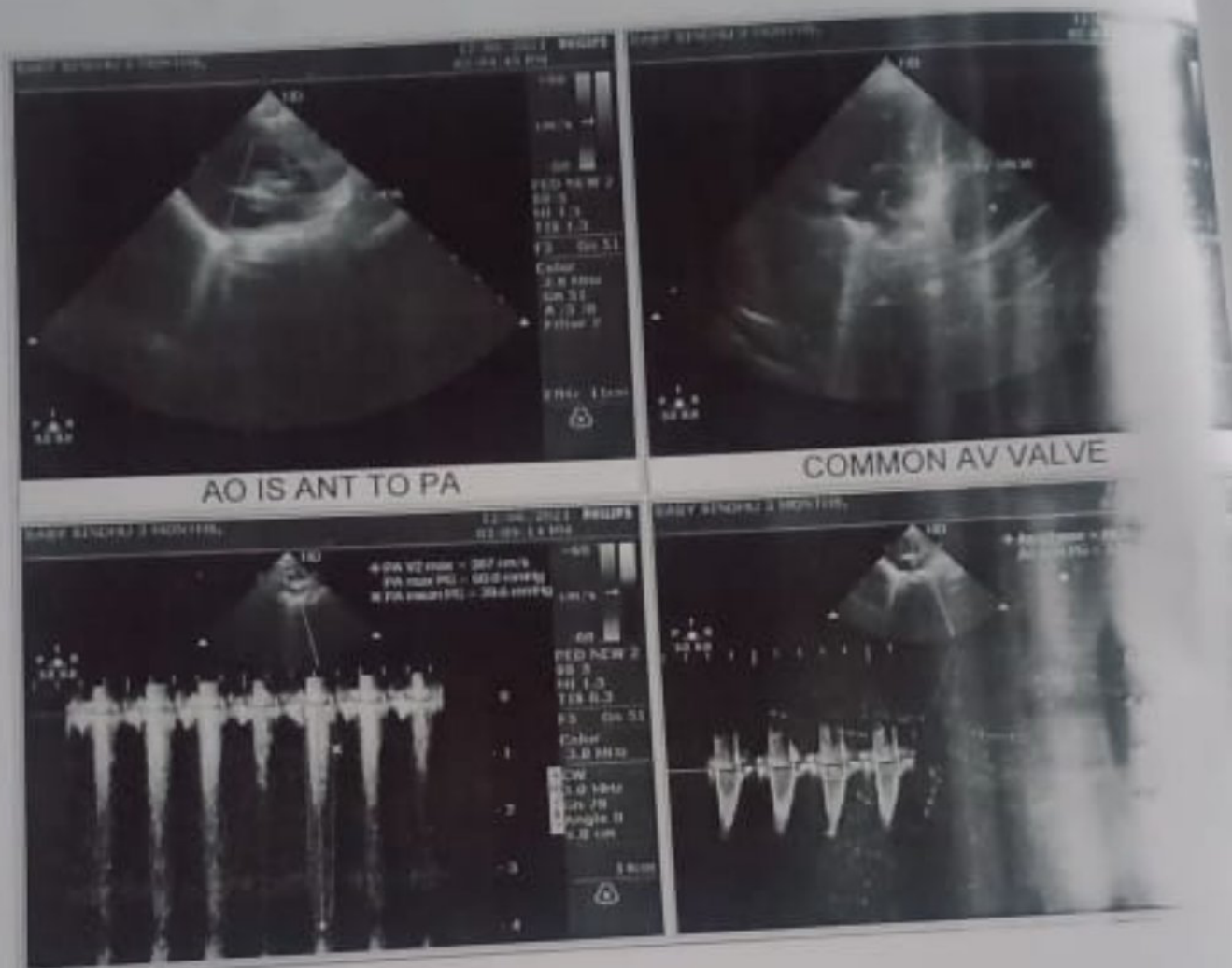

Dr

 **भारत सरकार**
GOVERNMENT OF INDIA



पंकज कुमार
Pankaj Kumar
जन्म तारीख/DOB: 12/01/1996
पुरुष Male



5911 2587 2607

आधार - आम आदमी का अधिकार

 **भारतीय विशिष्ट पहचान प्राधिकरण**
UNIQUE IDENTIFICATION AUTHORITY OF INDIA

पता:
S/O भिखारी प्रसाद यादव,
गांव बासोडीह, पोस्ट बासोडीह
थाना सतगावाँ, बासोडीह,
सतगावा, कोडरमा
झारखण्ड, 825132

Address:
S/O Bhikhari Prasad Yadav,
village basodih, post basodih
thana satagwan, Basodih,
Satgawan, Koderma
Jharkhand, 825132

5911 2587 2607

Aadhaar - Aam Aadmi ka Adhikar